Lentigo Maligna Melanoma

Pearls



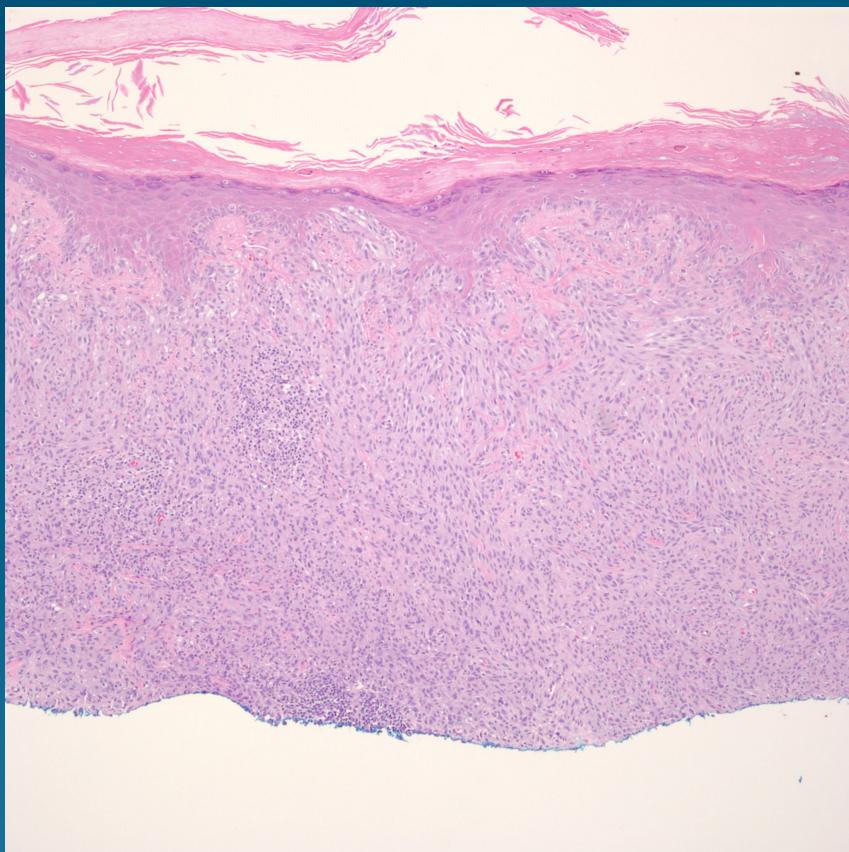

- Lentiginous junctional melanocytic proliferation of cytologically atypical to malignant melanocytes
- Majority of melanocytes have spindled appearance
- Cytologically malignant melanocytes with scattered atypical mitotic figures
- Melanin pigment may be scant or absent, may need to confirm with IHC